Small Intestine

It is divided into duodenum, jejunum and ileum.

- **Mucosa:** characteristic features-
 - ✓ Plicae circularis (valves of Kerkring)
 - ✓ Villi & Microvilli
 - ✓ Goblet cells (few)
 - ✓ Crypts of Lieberkuhn (intestinal glands)
 - ✓ Glands are lined by columnar cells, goblet cells, Paneth cells & enteroendocrine cells



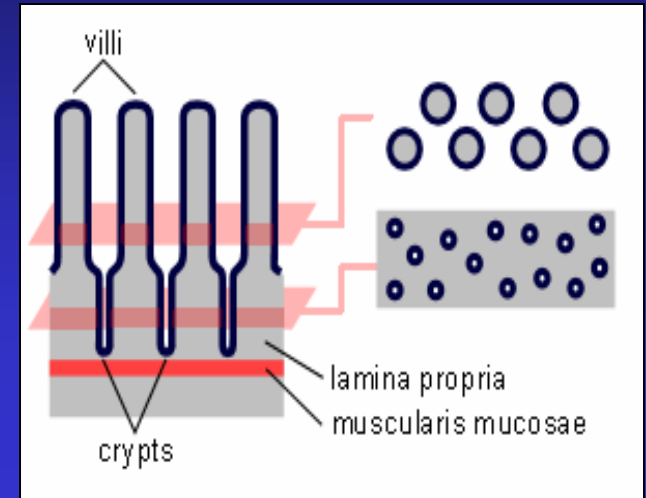

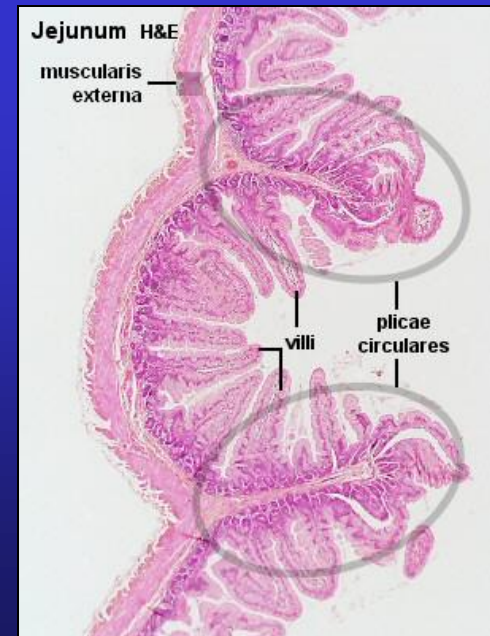

Gastrointestinal tract histology

Aim of this lecture

The students must understanding the following

- Parts of the Large Intestine and small intestine.
- Basic layers of small and large bowel
- Intestinal Folds and Projections
- Characteristics of the Colon

The Small Intestine

- Plays key role in digestion and absorption of nutrients
- 90% of nutrient absorption occurs in the small intestine

Segments of the Intestine



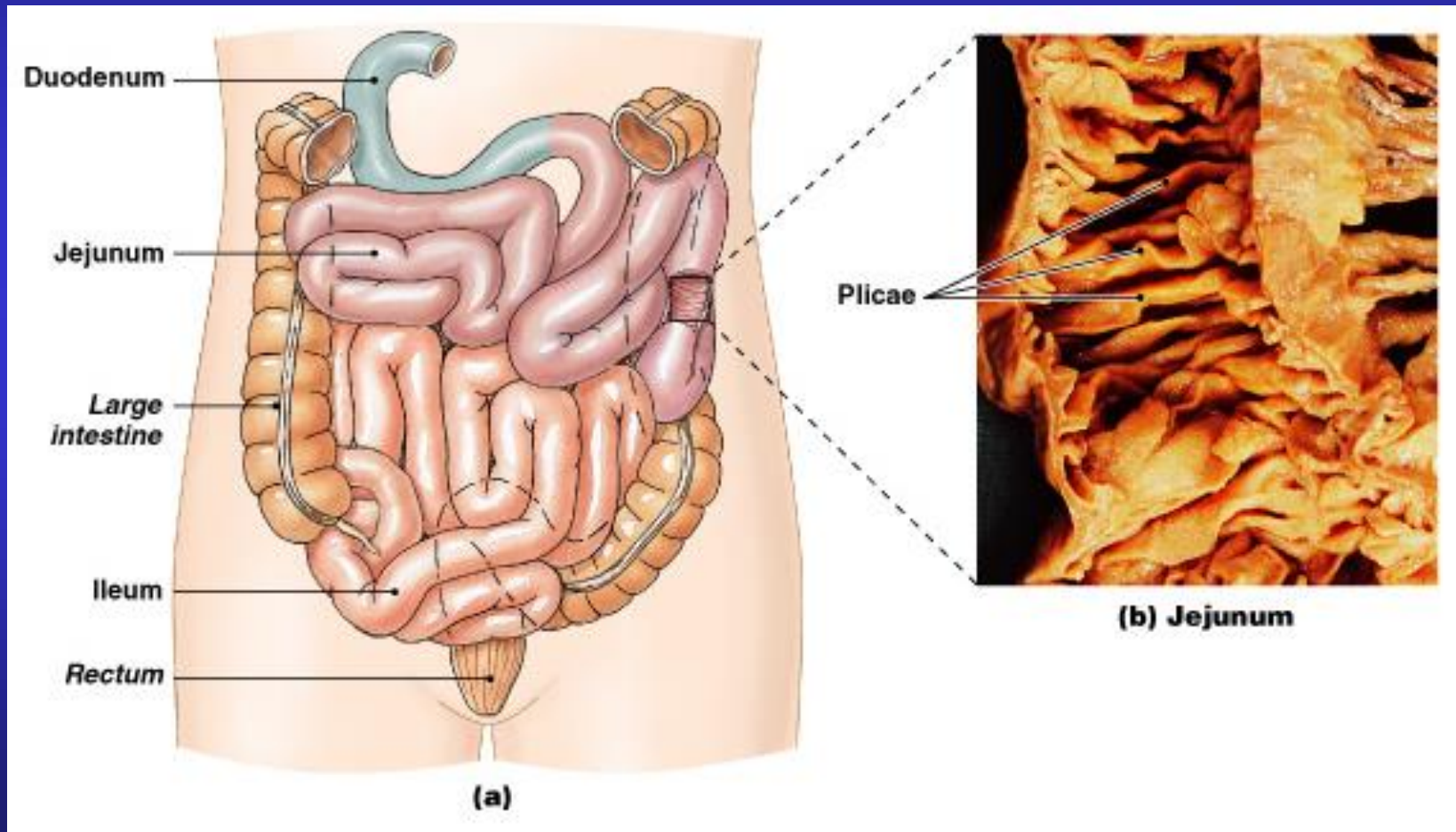

Segments of the S.I.

- S.I. Runs from pyloric sphincter to the ileocecal valve; 3 segments:
- The Duodenum is the 25 cm (10 in.) long segment of small intestine closest to stomach
 - “Mixing bowl” that receives chyme from stomach, digestive secretions from pancreas and liver
- The Jejunum is the 2.5 meter (8.2 ft) long middle segment and is the location of most chemical digestion and nutrient absorption
- The Ileum is the final 3.5 meter (11.48 ft) long segment, joins large intestine at ileocecal valve

Intestinal Folds and Projections

- Structural modifications of the small intestine wall increase surface area
- Plicae = Largest; deep transverse (circular) folds in intestinal lining; permanent features (they do not disappear when small intestine fills)
- Intestinal Villi: a series of fingerlike projections of mucosa
- Villi are covered with simple columnar epithelium which themselves are have many plasma membrane projections called microvilli
- All serve to increase surface area for absorption (altogether by 600x)

Intestinal Histology

- Absorptive columnar cells
- Goblet cells between columnar epithelial cells eject mucins onto intestinal surfaces
- Enteroendocrine cells in intestinal glands produce intestinal hormones:
 - gastrin
 - cholecystokinin
 - Secretin
- Peyer's patches are found in the submucosa

Lacteals

- Each villus lamina propria has ample capillary supply (to absorb nutrients) and nerves
- In addition, each villus has a central lymph capillary called a lacteal. These are larger than the blood capillaries and thus can absorb larger particles into the body, such as lipid droplets.
- Muscle contractions move villi back and forth to facilitate absorption and to squeeze the lacteals to assist lymph movement

Small Intestine



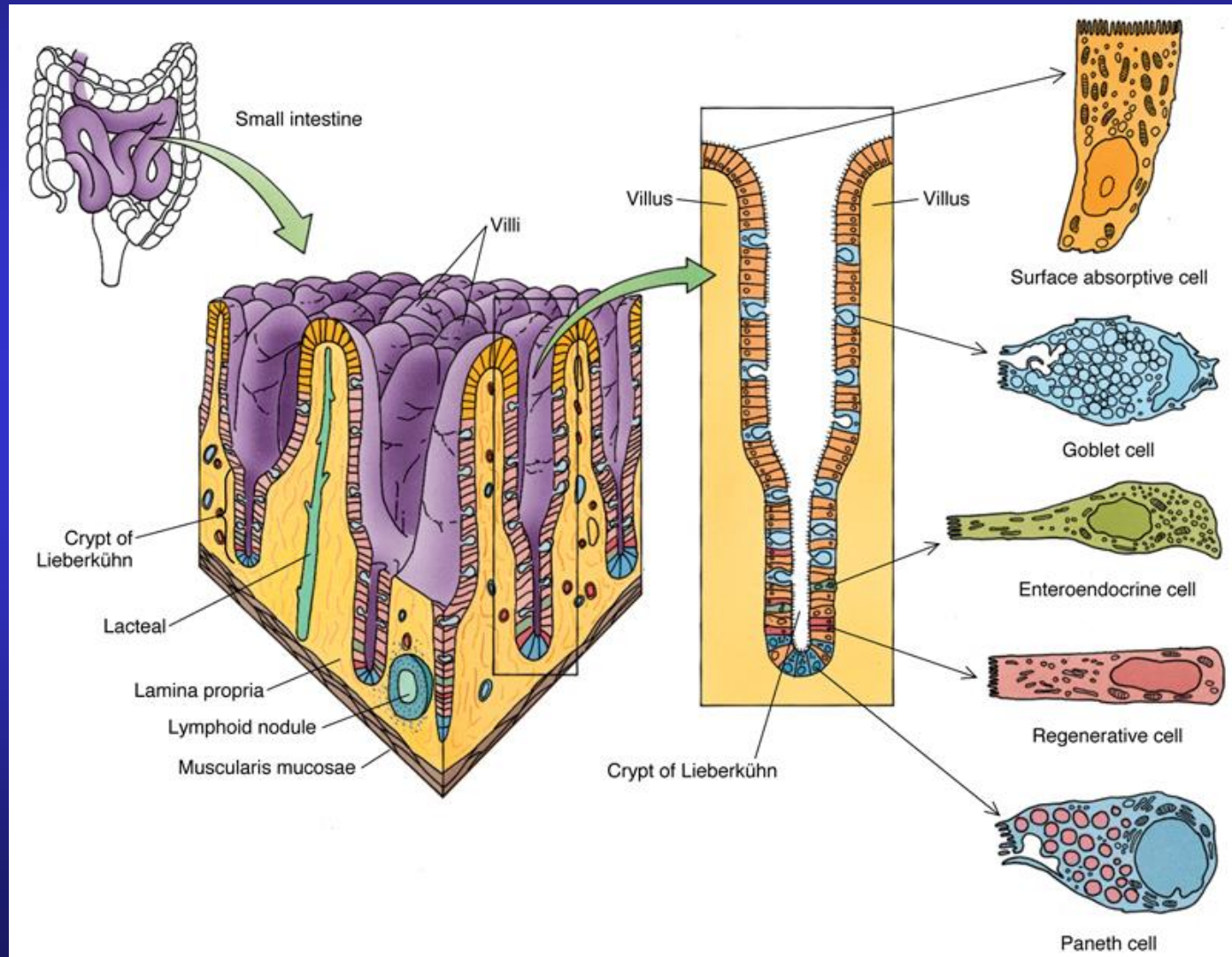

Small Intestine

- **Submucosa:** contains blood vessels, lymphatics and Meissner's plexus.
- **Muscularis externa:** Outer longitudinal and inner circular layers of smooth muscle.
- **Serosa/Adventitia**



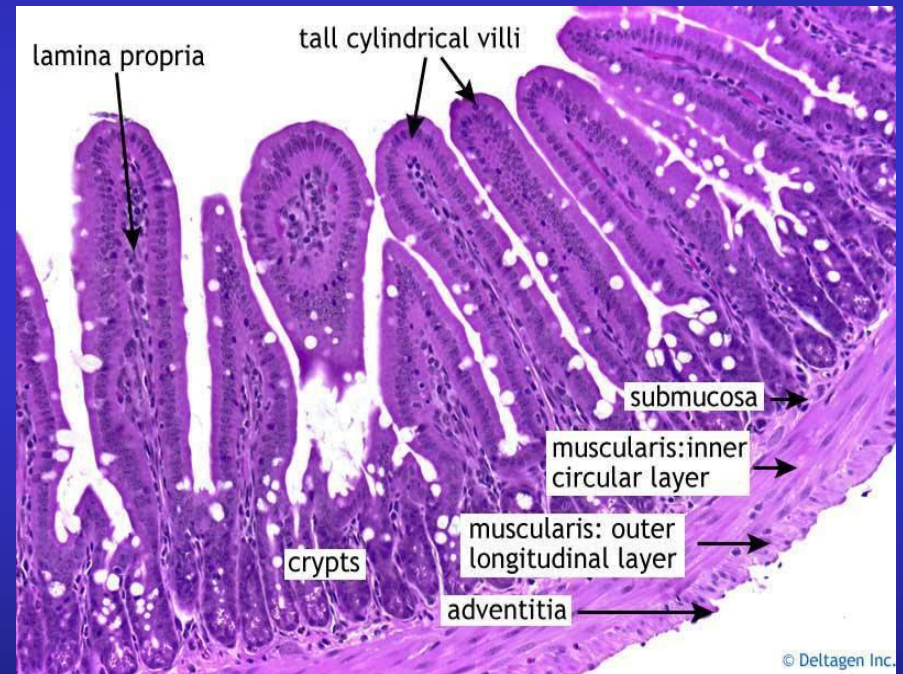

Duodenum

Presence of Brunner's glands
in submucosa

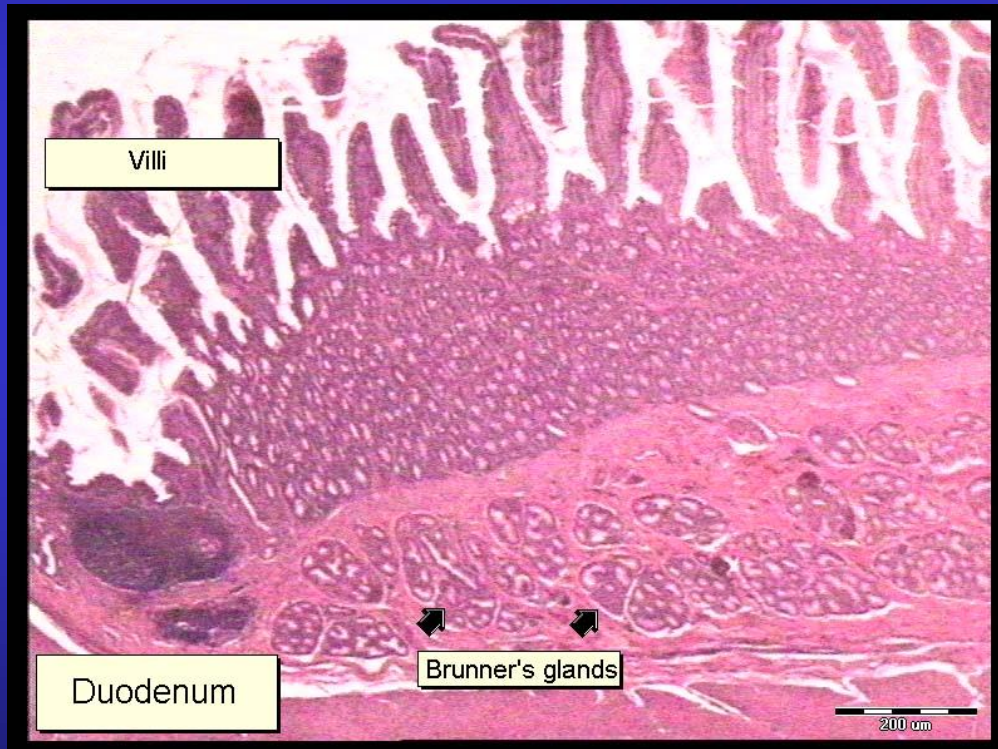

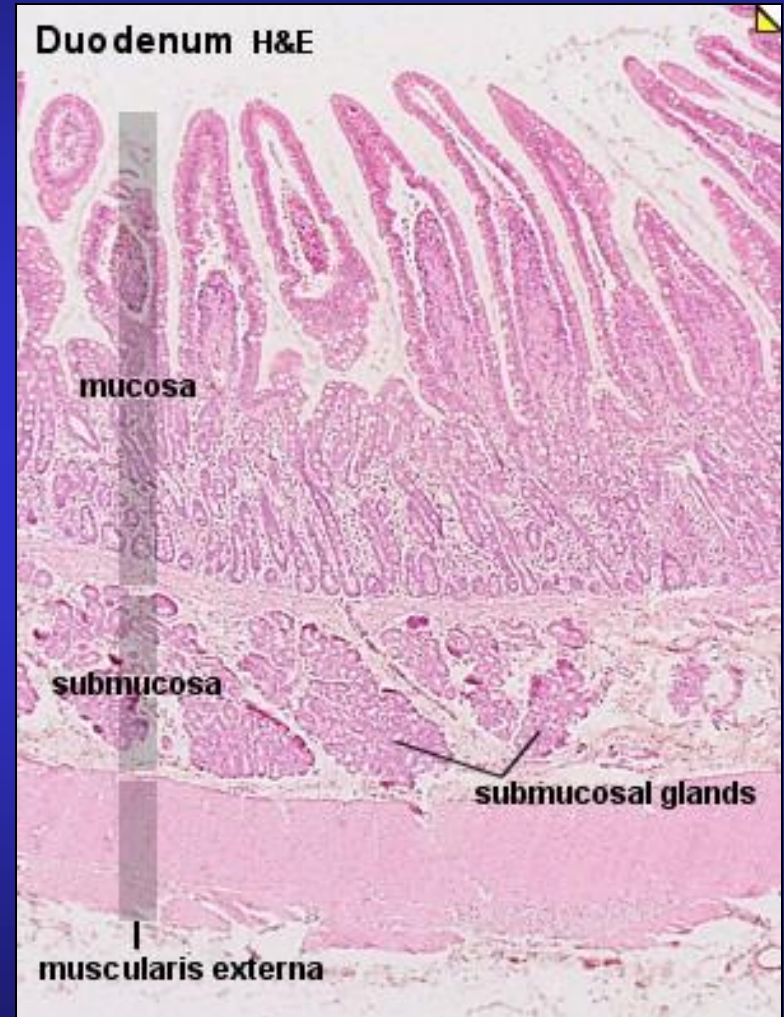

High power view of the Duodenal Mucosa



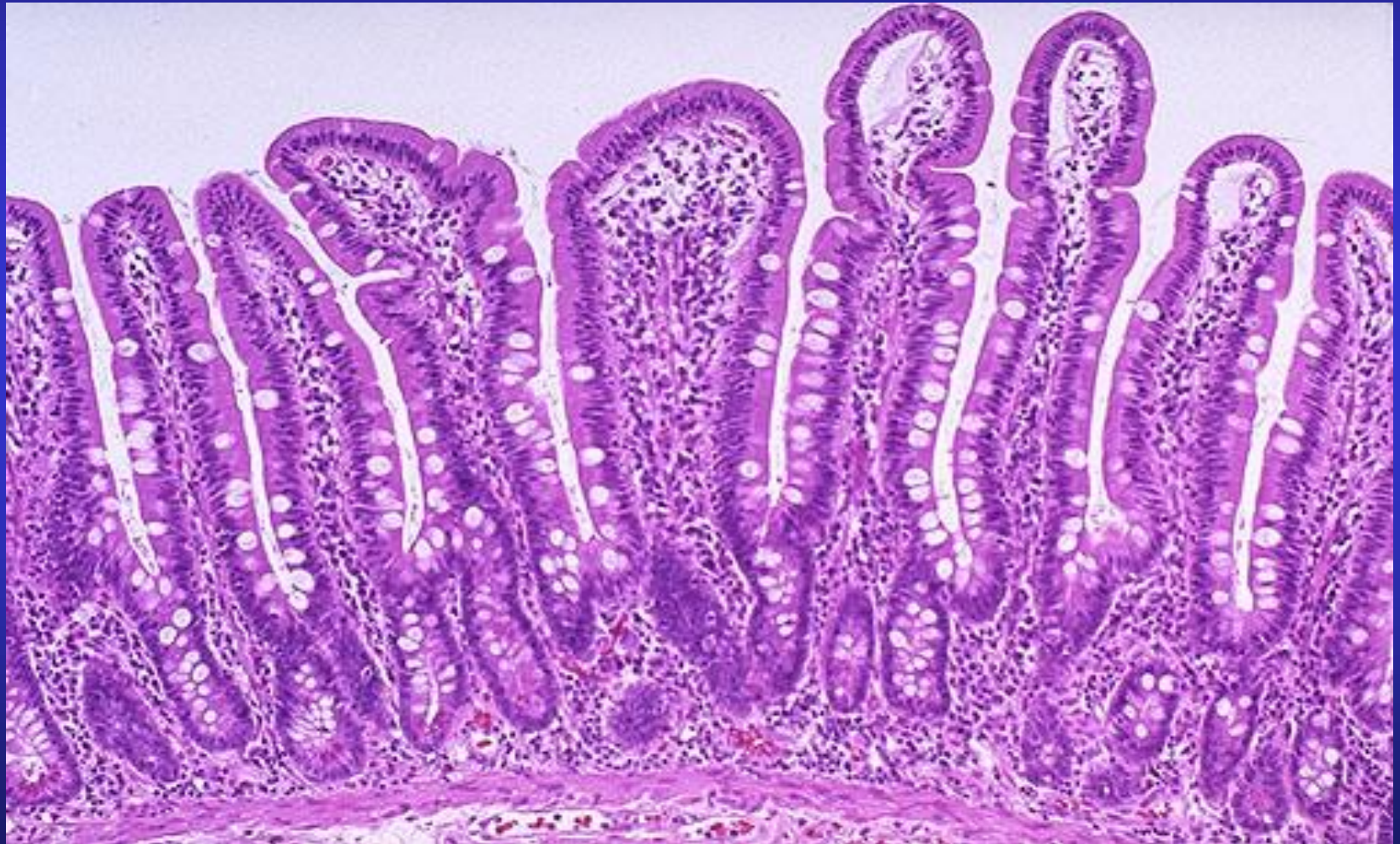

Jejunum

- Villi are tongue shaped.
- Absence of Brunner's glands.



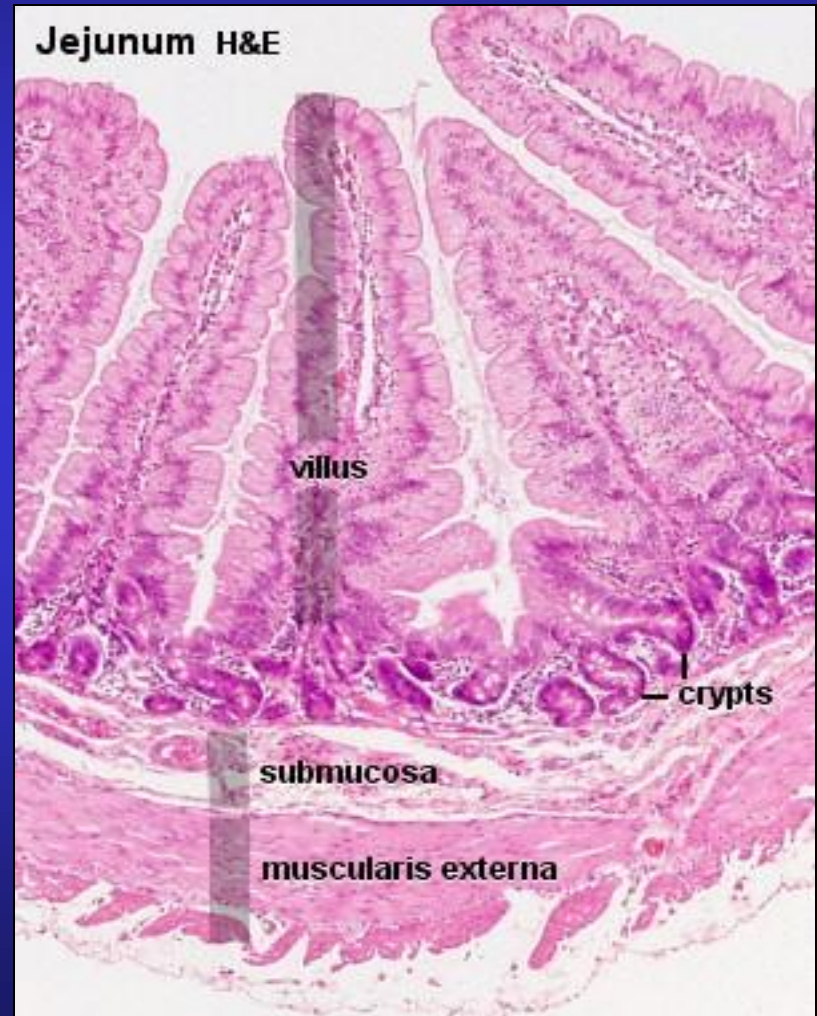

Ileum

- Presence of lymphoid aggregations in lamina propria known as **Peyer's patches**.
- Villi are short & finger like.



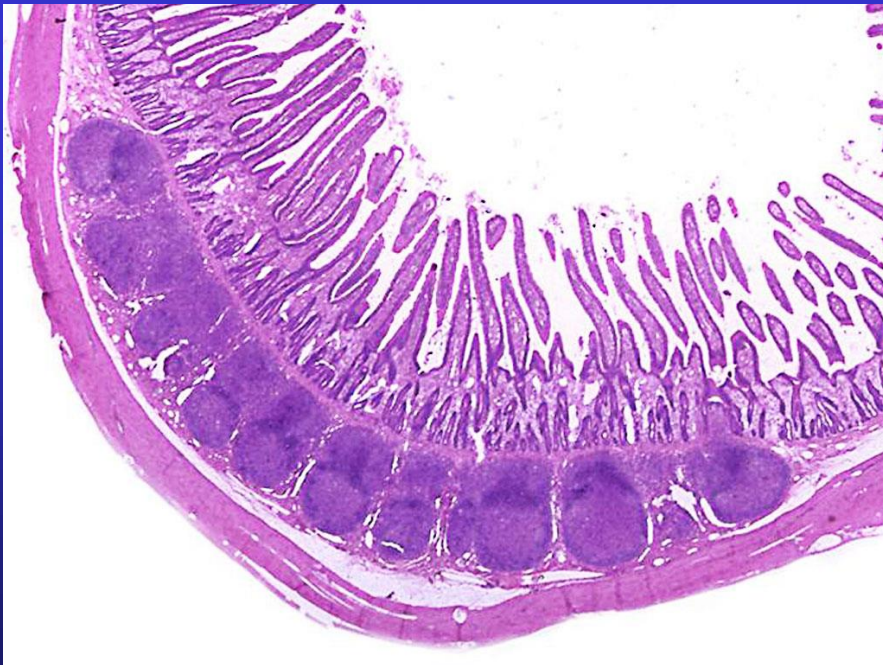

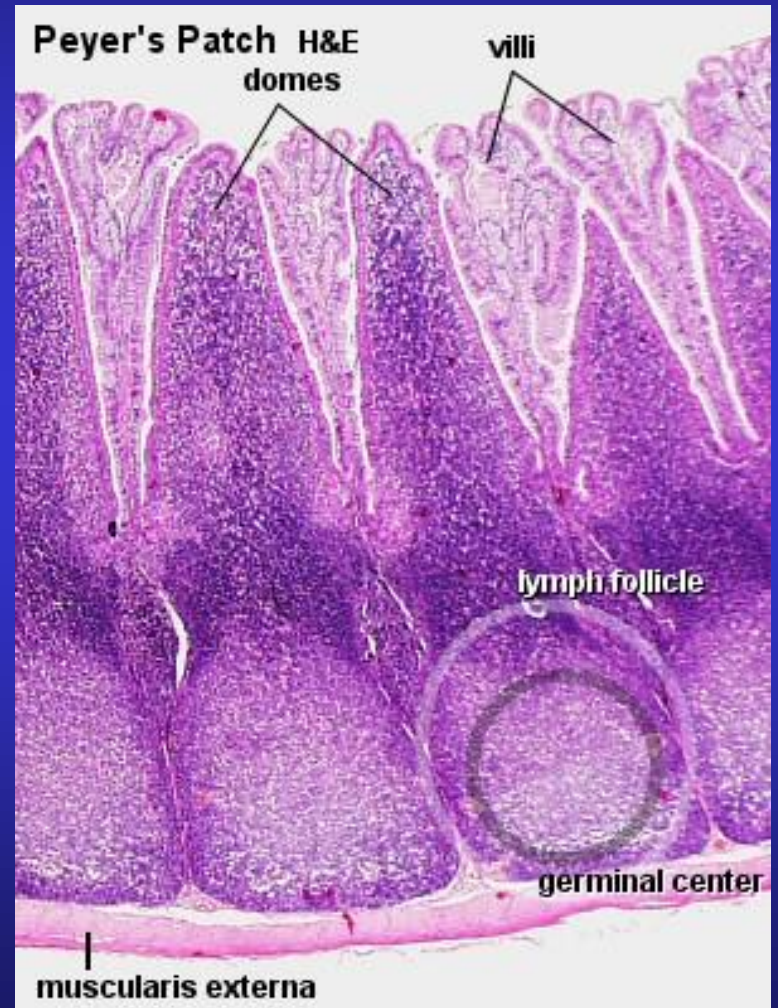

The Large Intestine

- Also called large bowel
- Horseshoe-shaped, about 1.5 meters long and 7.5 cm wide
- Extends from end of ileum to anus
- Lies inferior to stomach and liver
- Frames the small intestine
- Functions
 - Reabsorption of water [the last 15-20%]
 - Compaction of intestinal contents into feces
 - Absorption of important vitamins produced by bacteria
 - Storage of fecal material prior to defecation

Parts of the Large Intestine

- Cecum:
 - the pouchlike first portion
 - Has wormlike appendix projecting from it
- Colon:
 - the largest portion
- Rectum:
 - the last 15 cm of digestive tract
- Anal canal

The Colon

- Has a larger diameter (this is why it is called large) and thinner wall than small intestine
- The wall of the colon forms a series of pocketlike pouches (haustra) giving it a segmented appearance
- Haustra permit expansion and elongation of colon

Colon Muscles

- 3 longitudinal bands of smooth muscle (taeniae coli) run along outer surfaces of colon deep to the serosa (similar to outer layer of muscularis externa)
- Muscle tone in taeniae coli creates the haustra

Large Intestine

- It consists of: appendix, colon, rectum and anal canal.
- Mucosa: Absence of Plicae circulares and villi
 - Presence of **Microvilli**
 - Presence of **Crypts of Lieberkuhn**
 - Presence of **Goblet cells** in large number
- Submucosa
- Muscularis externa:
 - Inner circular layer - thin compared to small intestine.
 - Outer longitudinal layer- forms **Taenia coli**.
- Adventitia: **Appendices epiploicae** (peritoneum forms pouch like processes filled with fat)

Large Intestine



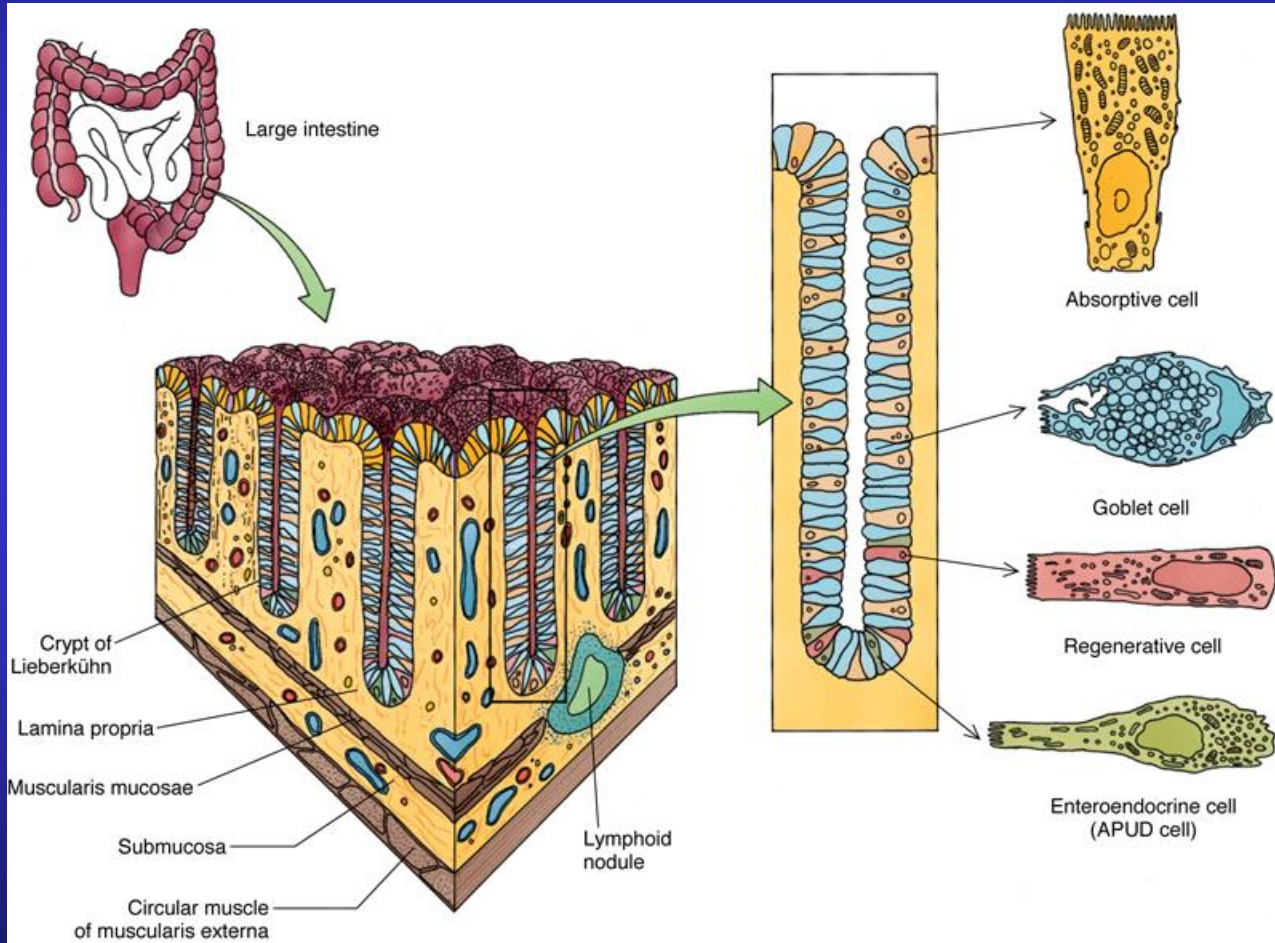

Magnified view of a villus



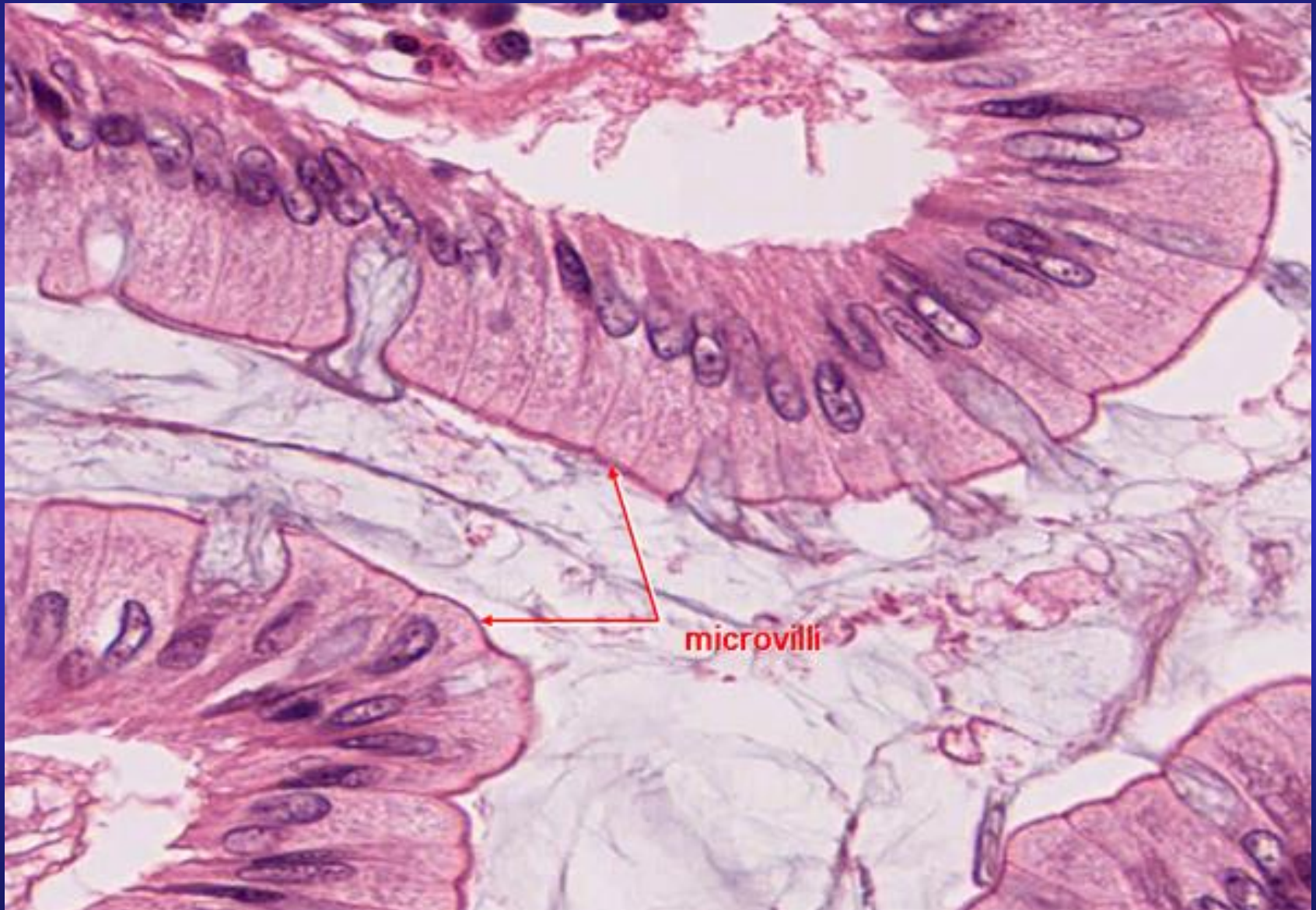

Large Intestine



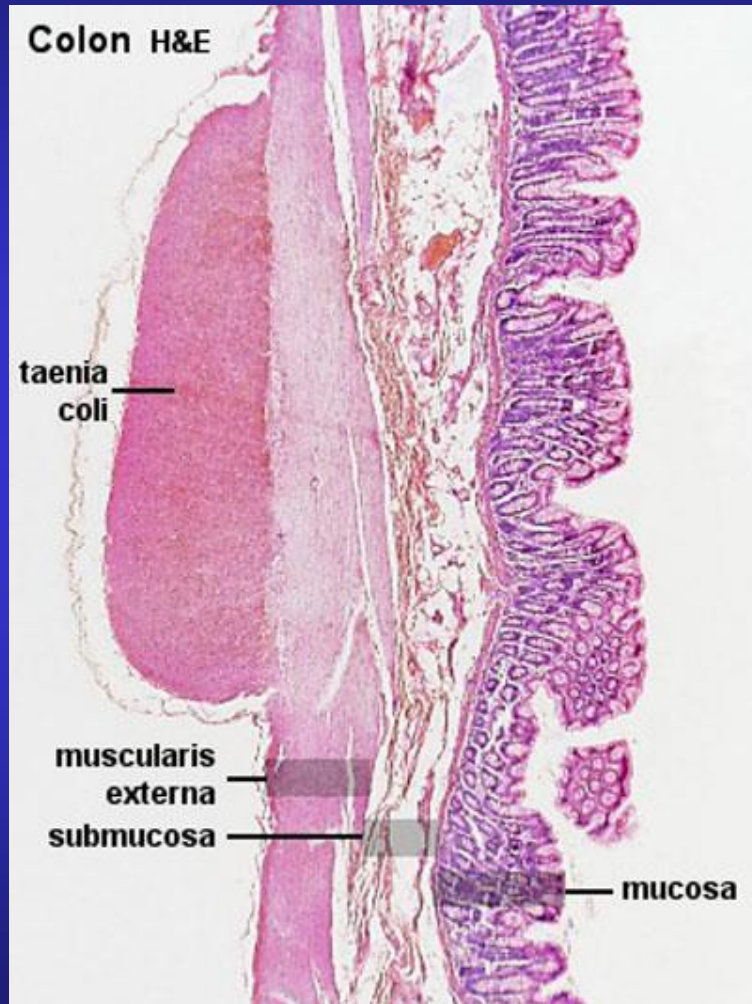

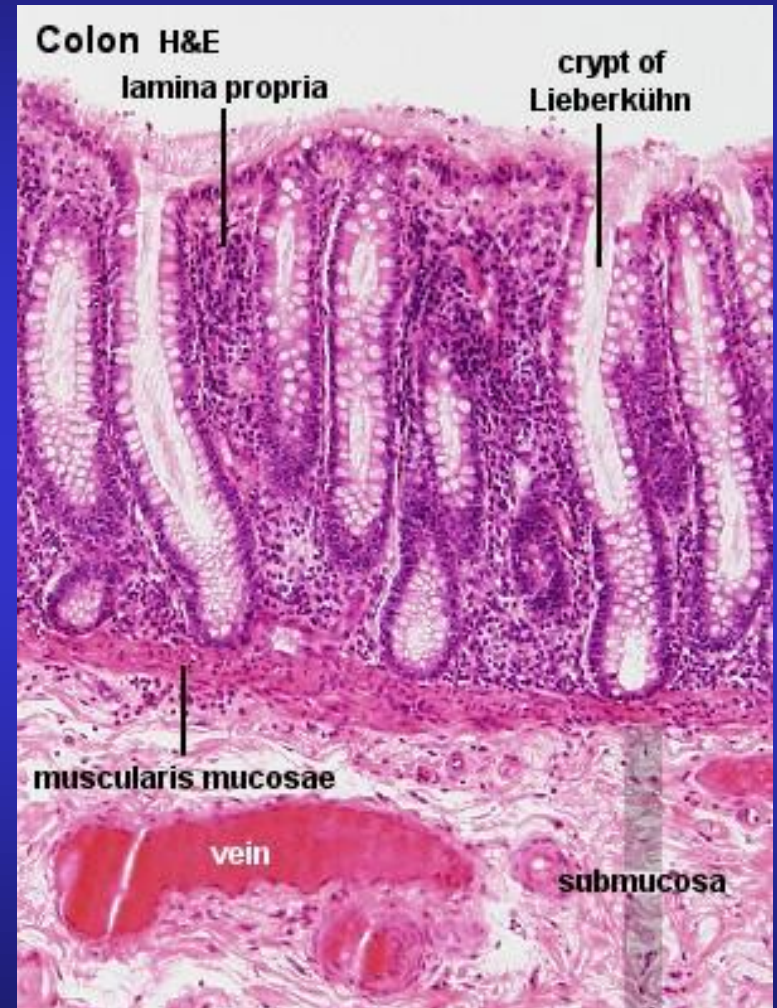

Mucosa and Glands of the Colon

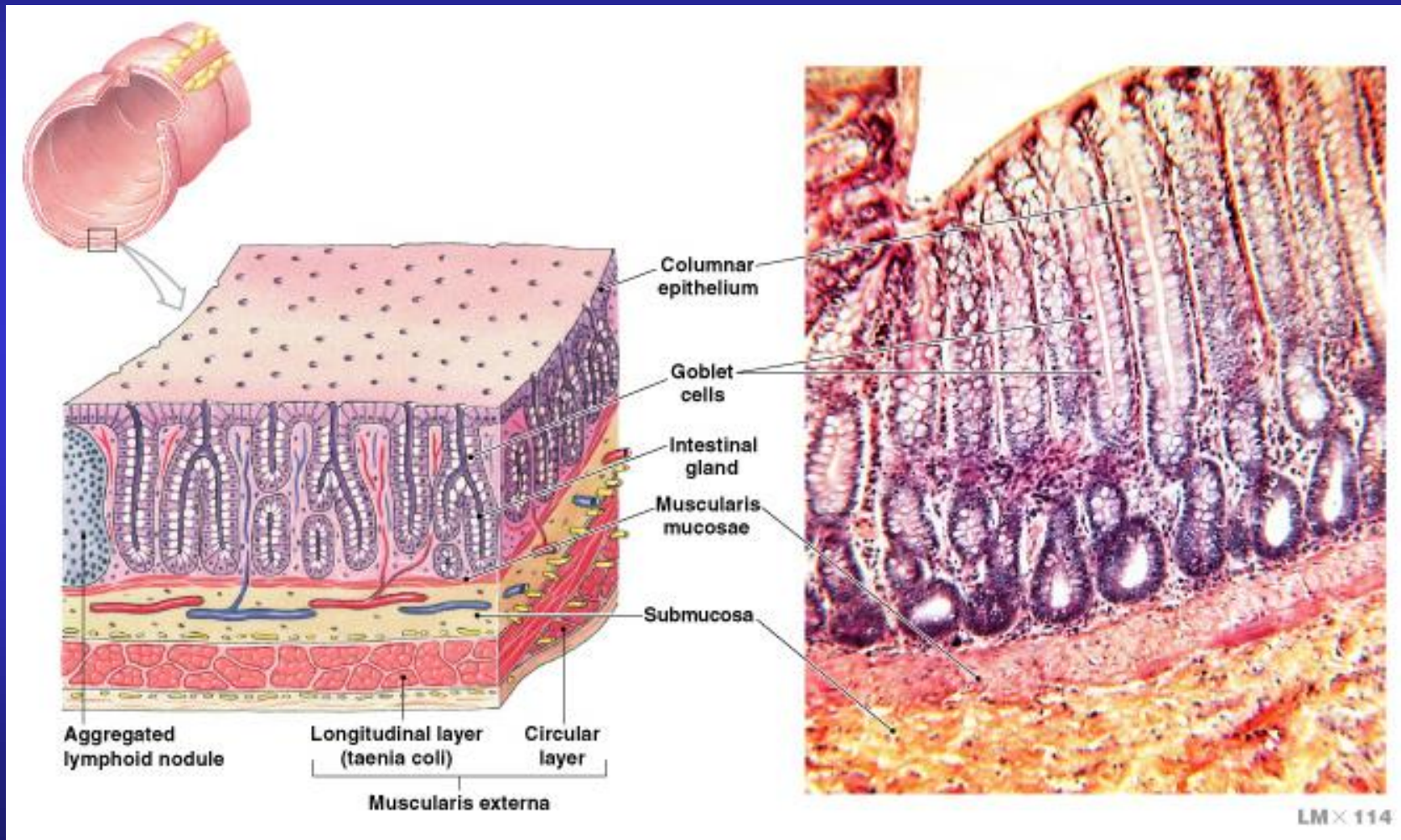

Figure 24-24

Vermiform Appendix

- A small blind-ending diverticulum.
- **Large accumulations of lymphoid tissue** in lamina propria which may extend into submucosa.
- Intestinal villi are usually absent.
- Crypts are poorly formed.
- Muscularis externa is thin.
- Absence of taenia coli.



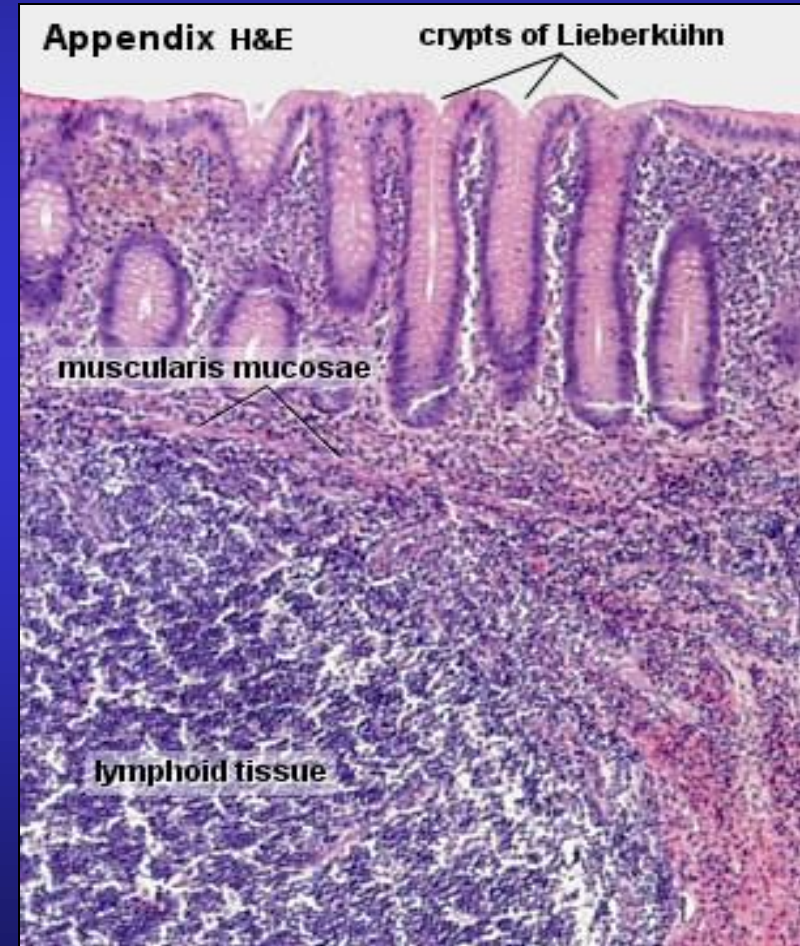

Characteristics of the Colon

- Lack villi
- Abundance of goblet cells
- Presence of distinctive intestinal glands in crypts
 - deeper than glands of small intestine
 - dominated by goblet cells
- Mucosa of the large intestine does not produce enzymes
 - Provides lubrication for fecal material
- Large lymphoid nodules are scattered throughout the lamina propria and submucosa
- The longitudinal layer of the muscularis externa is reduced to the muscular bands of taeniae coli

Vermiform Appendix



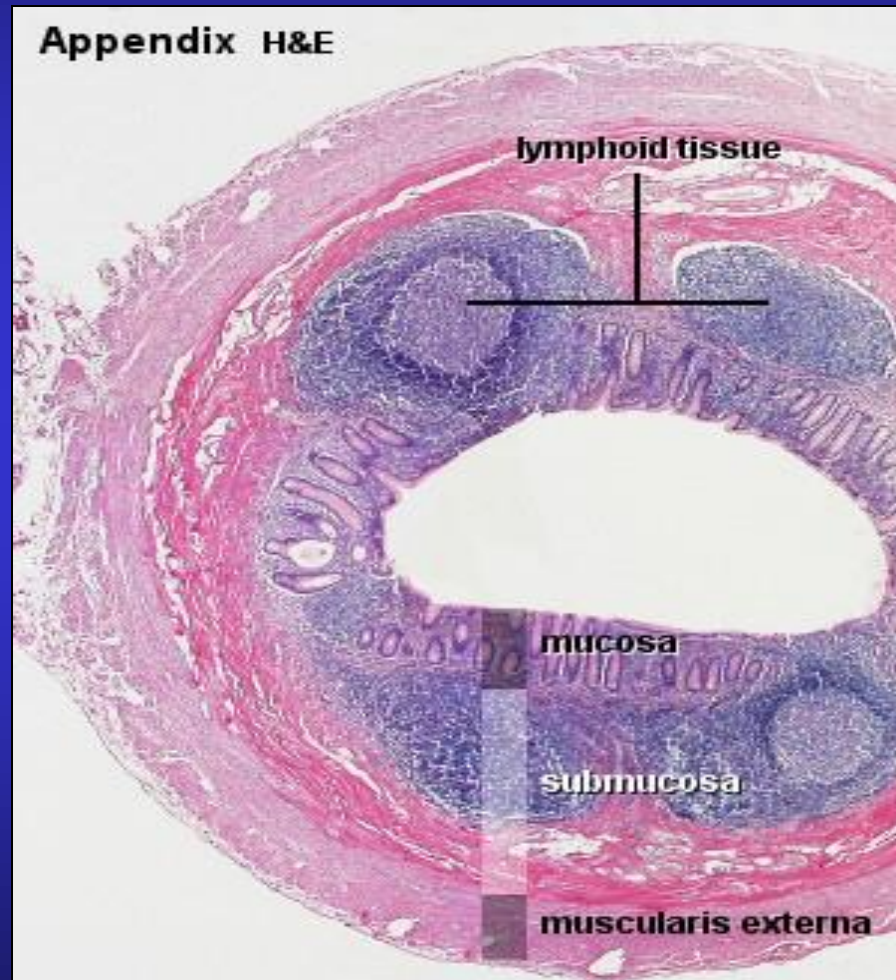

Rectum

- Intestinal glands are straight, like test tubes.
- A continuous coat of longitudinal muscle is present.
- Absence of taenia.
- Absence of appendices epiploicae.

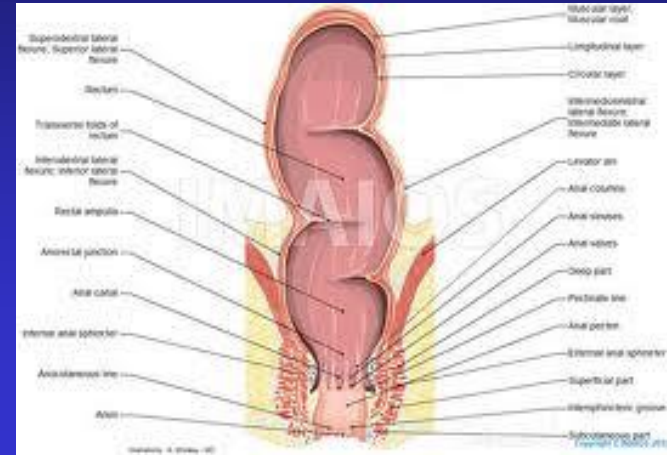

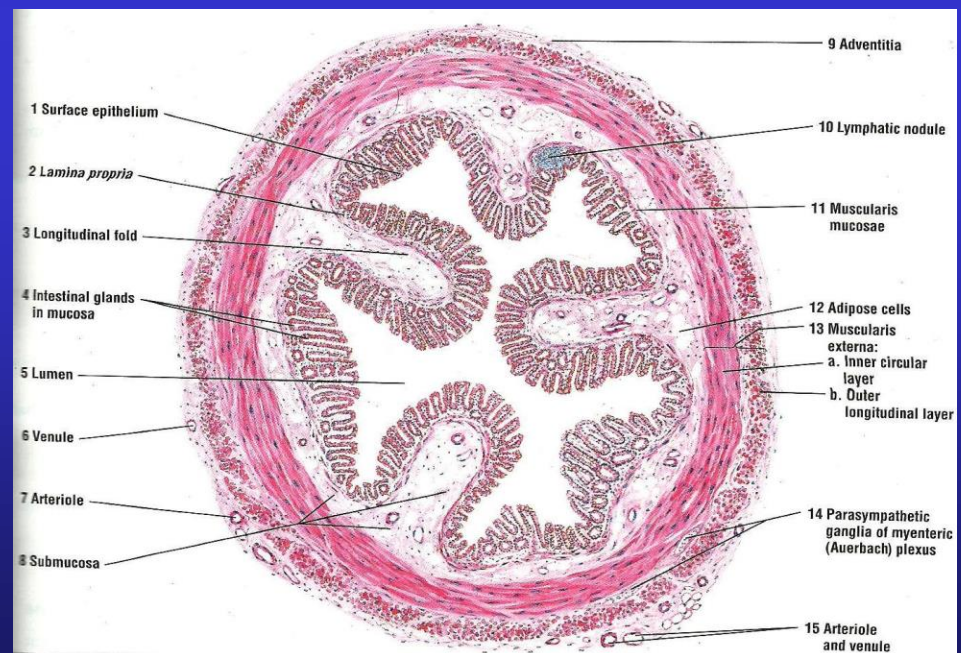

Anal Canal

- Epithelium: upper part-simple columnar, middle part-stratified squamous non-keratinized, lower part-covered by true skin.
- Mucosa has characteristic longitudinal folds-**Anal columns**.
- Small mucosal folds between the anal columns -**Pectinate line**.
- Crypts disappear below this line.
- Muscularis externa-circular muscle forms involuntary **internal anal sphincter**.



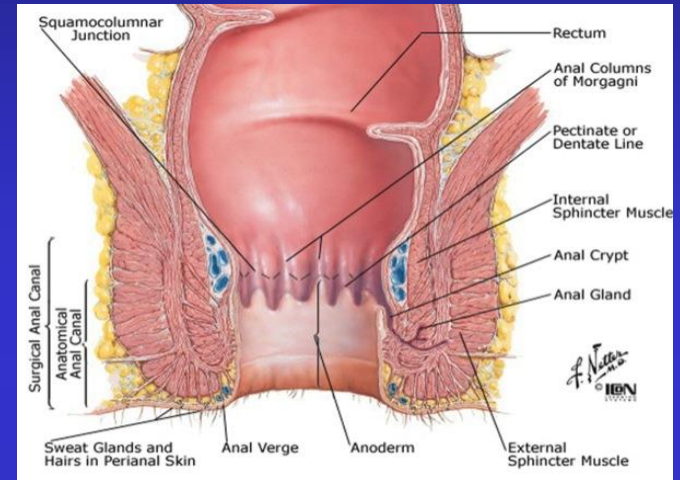

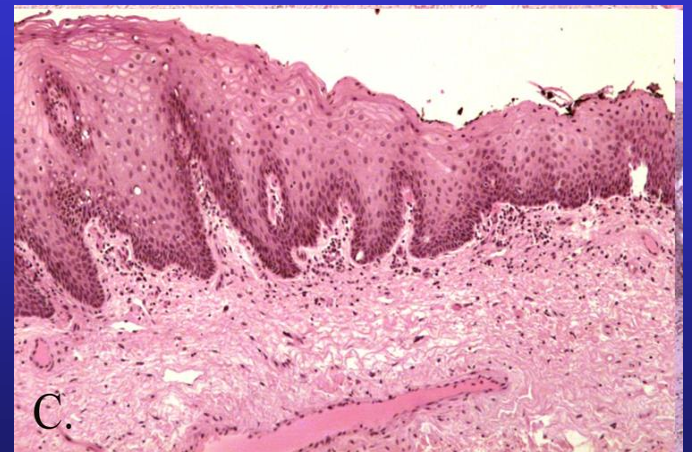

Ano-rectal Junction

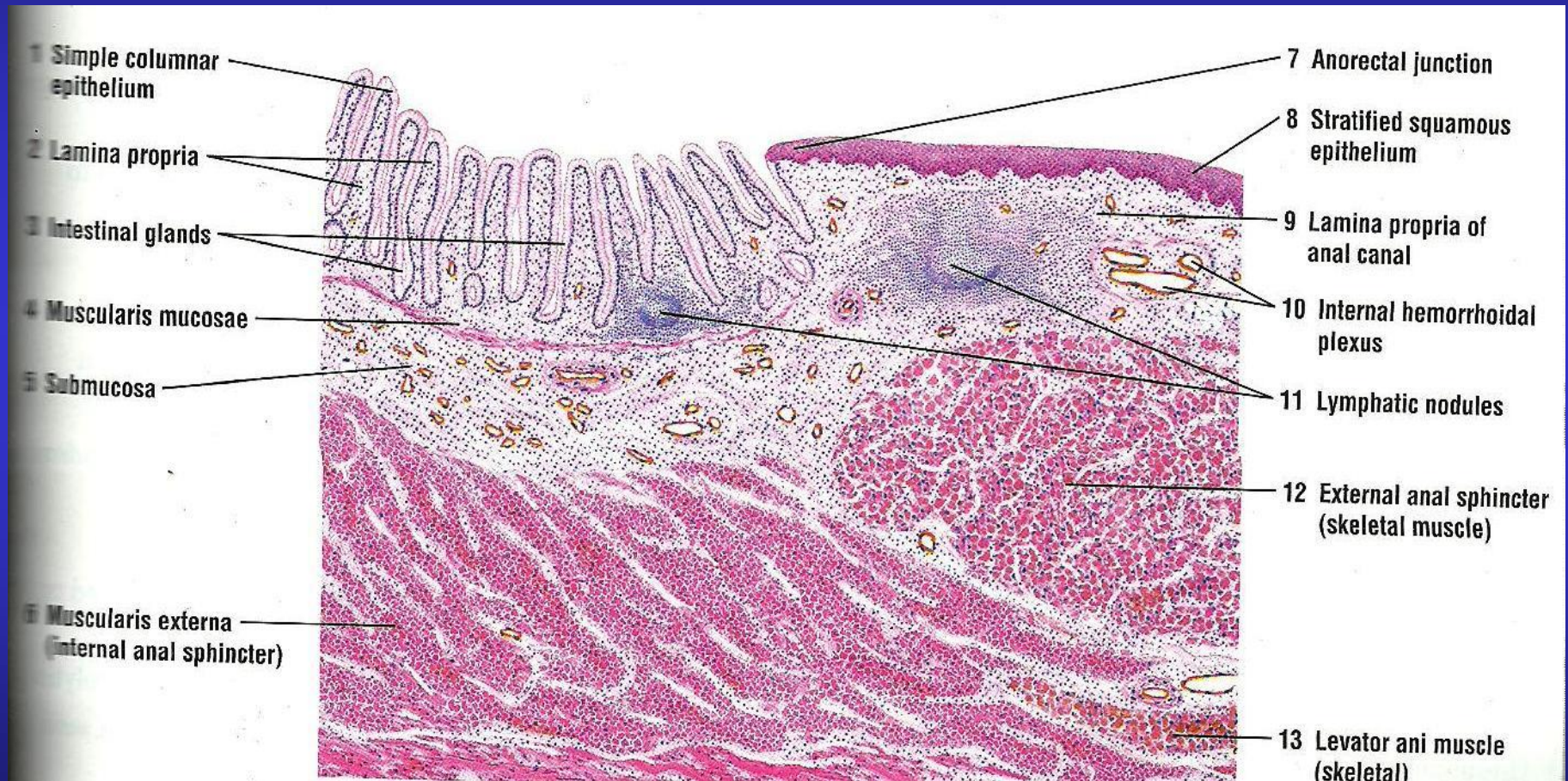

Esophagus

Stomach

Small
Intestine

Large Intestine



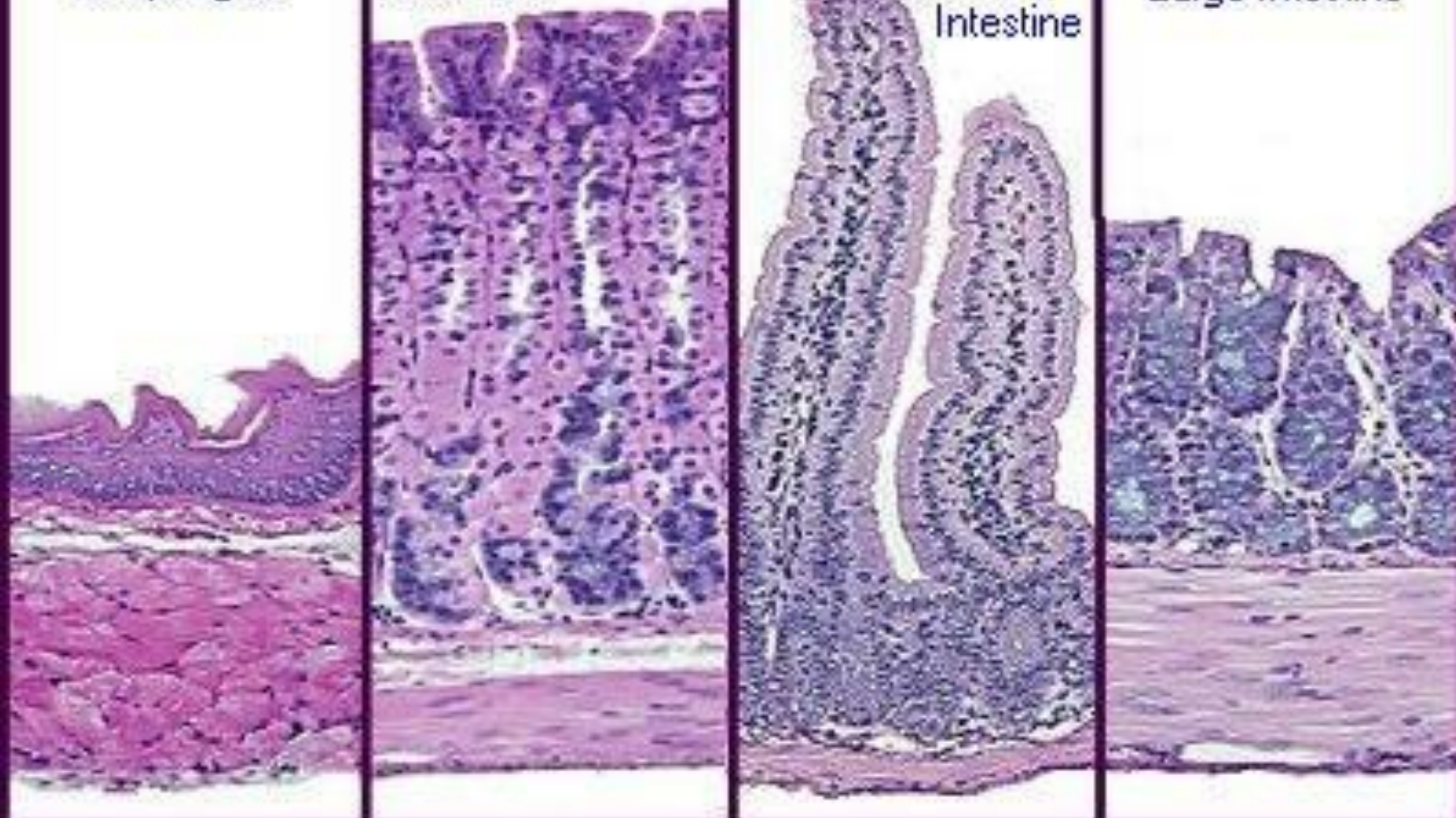

MCQ

Q3. Plica circularis is a feature of:

- a. Oesophagus
- b. Stomach
- c. Small intestine
- d. Large intestine

MCQ

Q4. Taenia coli is present in:

- a. Oesophagus
- b. Stomach
- c. Small intestine
- d. Large intestine

MCQ

Q5. Abundant lymphoid tissue in lamina propria is a feature of:

- a. Oesophagus
- b. Stomach
- c. Duodenum
- d. Appendix